#### CASE REPORT

Neurol Med Chir (Tokyo) 52, 607 ~ 611, 2012

# Tuberculum Sellae Meningioma Causing Progressive Visual Impairment During Pregnancy

—Case Report—

Satoshi Shitara,<sup>1</sup> Naoki Nitta,<sup>1</sup> Tadateru Fukami,<sup>1</sup> and Kazuhiko Nozaki<sup>1</sup>

<sup>1</sup>Department of Neurosurgery, Shiga University of Medical Science, Otsu, Shiga

# **Abstract**

A 29-year-old woman in the 17th week of pregnancy presented with blurred vision and visual impairment of both eyes. Magnetic resonance imaging revealed a tuberculum sellae meningioma. Visual impairment progressively worsened, and surgical resection was performed in the 19th week of pregnancy without fetal heart monitoring. The intra- and postoperative courses were without complications. Her visual acuity and field almost fully recovered immediately after the operation. She delivered a healthy normal baby on the expected day.

Key words: brain tumor, tuberculum sellae meningioma, pregnancy, visual impairment, hormonal receptor

Received August 23, 2011; Accepted September 20, 2011

## Introduction

Intracranial tumors during pregnancy were first described in 1898.<sup>3)</sup> Only seven women with primary brain tumors during pregnancy were found among 126,413 pregnancies over 13 years,<sup>10)</sup> and two of the seven women had meningiomas. Intracranial tumors during pregnancy is a rare event, with few reports of brain tumor associated with pregnancy.<sup>7)</sup> A PubMed search using the keywords "tuberculum," "sellae," "meningioma," and "pregnancy" identified only seven cases. We treated a pregnant woman with tuberculum sellae meningioma causing progressive visual impairment of both eyes within a month.

# Case Report

A 29-year-old woman, gravida 1 in the 17th week of pregnancy, presented with a 2-week history of blurred vision and progressive visual impairment of both eyes. There were no other neurological symptoms. Neuro-ophthalmological examination found decreased visual acuity to 0.9 in the left eye and left irregular homonymous hemianopia (Fig. 1A). Magnetic resonance imaging showed a suprasellar mass suspected to be meningioma measuring 21  $\times$  26  $\times$  15 mm with compression of the optic nerves and chiasm (Fig. 2).

She complained of a further decline in visual acuity in the 18th week of pregnancy. Neuro-ophthalmological reevaluation revealed further worsening in visual impairment as visual acuity had dropped to 0.2 in her left eye and 1.2 in her right eye. We planned to perform surgery without fetal heart monitoring after obstetrical and



Fig. 1 Visual field examination sheets before (A) and on the 6th day after (B) the operation (upper row: right eye, lower row: left eye) showing left irregular homonymous hemianopsia before the operation, and marked improvement after the operation.

anesthesiological consultations. No plan was made for emergent cesarean delivery even in the event of change in fetal heart monitoring because of the low risk. On the other hand, general anesthesia carries the same risks in both pregnant and non-pregnant women. We recommended surgical resection to her and her family because of the risk of irreversible blindness and reached consensus about performing the operation.

The tumor was exposed via a left pterional approach and a subfrontal approach, and Simpson grade II excision of the tuberculum sellae meningioma was performed (Fig. 3). The left side was chosen for the surgical approach because of worse visual function in her left eye. Intraoperatively, the optic canal was unroofed early before dissection. Tumor consistency was very soft, and the tumor was hypervascular with feeding arteries from right internal carotid artery. The structure considered to be the pituitary stalk was preserved to minimize the risk of possible hormonal impairment during pregnancy. Intravenous administration of methylprednisolone acetate (1000 mg) was performed during the operation, and continued (500 mg per day) for 2 days after the operation to protect the optic nerves from damage. Her visual symptoms rapidly improved, and on the 6th day after operation, neuro-

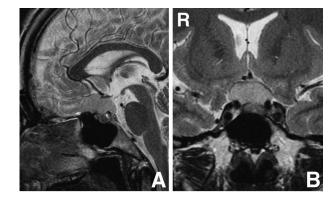

Fig. 2 Sagittal (A) and coronal (B) T<sub>2</sub>-weighted magnetic resonance images before the operation showing the location of the tumor.

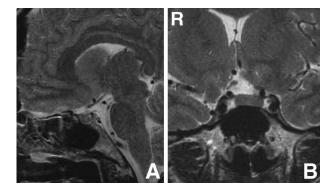

Fig. 3 Sagittal (A) and coronal (B) T<sub>2</sub>-weighted magnetic resonance images after the operation showing gross total removal of the tumor.

Table 1 Reported cases of tuberculum sellae meningioma during pregnancy

MIB-1 index	ND	N D	2-5%	ND	ND	Ŋ	ND	2.5-3%
ER	ND	ND	ND	ND	N	I	1	1
PgR	ND	ND	20%	ND	ND	+	+	+
Visual impairment	improved	unchanged	complete recovery	improved	ND	complete normaliza- tion	full recovery	complete
Excision of meningioma	28th	25th	3 days after childbirth	3 mos postpartum	30th	ND	40 wks postpartum	18th
Delivery	40 wks spontaneous vaginal birth	aborted 5 days after resection	34th	spontaneous vaginal birth	forceps assisted vaginal birth	ND	30th	spontaneous vaginal birth
Complica- tions	nothing	transtentorial herniation	ND	ND	ND	ND	preterm delivery	nothing
Other symptoms	nothing	fecal and urinary incontinence, irrational talk, and behavior inability to walk	ND	ND	headache, nausea, and vomiting for 3 mos	morning headache	headache, nausea, and vomiting for 4 mos	nothing
Complaint of visual impairment (wks)	28th	8th estimated	25th	24th	16th	17th	24th	13th
Age (yrs)/ Obstetric history*	33/0G0P	35/ND	31/1G1P	35/2G1P	30/2G1P	32/3G2P	27/ND	29/0G0P
Author (Year)	Balki and Manninen (2004) <sup>1)</sup>	Idowu et al. (2004) <sup>9)</sup>	Ebner et al. $(2008)^{6)}$	Johnson et al. $(2009)^{11}$		Baxter et al. $(2009)^{2}$	Chacko et al. (2010) <sup>4)</sup>	Present case

\*Gravida (G) and para (P). ER: estrogen receptor, ND: no data, PgR: progesterone receptor.

ophthalmological examination showed marked recovery of visual functions. Visual acuity recovered to 1.5 in her right eye and 1.2 in her left eye, and the visual field defect improved to almost the normal range in both eyes (Fig. 1B), and no hypopituitarism was observed.

S. Shitara et al.

The histological diagnosis was meningothelial meningioma World Health Organization grade I. About 2.5–3% of the tumor cells were positive for Ki-67 antigen, and almost all tumor cells expressed the progesterone receptor (PgR) but were negative for the estrogen receptor (ER). She was discharged on the 15th day after the operation without complications, and she delivered a healthy normal baby on the expected day.

## **Discussion**

A total of eight cases including our case of tuberculum sellae meningioma were reviewed and analyzed (Table 1).<sup>1,2,4,6,9,11)</sup> The mean age at diagnosis was 31.5 years, and the mean gestational age at self-awareness of visual impairments was 19.3 weeks. The symptoms besides visual impairments were headache, nausea, and vomiting, and these symptoms were complaints before visual impairments occurred.

ER and PgR expression in tumor cells in cases of pregnant women is a matter of debate. Meningiomas may be hormonally responsive to progesterone and estrogen, and positive for PgR and/or ER,8,14) and might show rapid growth if these hormone levels became higher during the first and second trimester of pregnancy. Four cases including ours of the eight cases investigated these receptors and PgR was expressed in the tumor cells of all four cases. On the other hand, ER was not expressed in any tumor cells. ER is expressed in almost 30%, and PgR in 55-70% of all meningiomas regardless of pregnancy. 13,16) Therefore, the elevation of serum progesterone levels in the second trimester of pregnancy is likely to lead to the expansion of the volume of meningiomas with PgR. Any intervention should be done without delay if the visual impairment becomes progressive in a pregnant woman with suprasellar meningioma.

The timing of surgical excision is open to argument. In our case, we consulted with obstetricians and anesthetists. who expressed no opposition to surgical intervention, so we performed the surgical removal without fetal heart monitoring and with no plan to perform urgent cesarean delivery. As the visual impairment further worsened, we thought it was necessary to decompress the optic nerves before irreversible change occurred. In five cases including ours, surgical excision was performed before delivery, and three cases after delivery. In one case, the surgery was scheduled before delivery, but postponed because of imminent delivery.4) As a consequence, six cases showed improvement of visual symptoms regardless of the timing of operation, and one complicated case with tentorial herniation showed no improvement after the operation during pregnancy. The therapeutic strategy should be considered individually for a pregnant woman with a brain tumor. Recent safer anesthesia techniques allow general anesthesia for pregnant women. 1,5,15)

Surgical techniques are also important to preserve and improve visual functions by manipulating the optic nerve gently, avoiding heat and mechanical injuries, and preserving the vascular supply to the optic nerve. We recently reported the possibility of improved visual function by early optic canal unroofing in surgical resections of tuberculum sellae meningiomas and planum sphenoidale meningiomas by using the visual impairment score of the German Ophthalmological Society. <sup>12)</sup> Optic canal unroofing was also performed before dissection of tumor in the present case, which might influence the recovery of her visual functions. Unfortunately, the other reported 7 cases did not describe the surgical techniques and procedures.

The management of pregnant women with tuberculum sellae meningioma causing progressive visual impairment must be individualized considering the neurological and gestational conditions. The treatment plan should be considered with all medical personnel, and a cooperative network of obstetricians, anesthetists, and neurosurgeons is necessary to obtain a good clinical outcome.

#### References

- Balki M, Manninen PH: Craniotomy for suprasellar meningioma in a 28-week pregnant woman without fetal heart rate monitoring. Can J Anesth 51: 573-576, 2004
- Baxter DS, Smith P, Stewart K, Murphy M: Clear cell meningioma presenting as rapidly deteriorating visual field and acuity during pregnancy. J Clin Neurosci 16: 1502–1504, 2009
- Bernard MH: Rapid evolution of cerebral sarcoma during the course of pregnancy and the after effects of childbirth. Obstet Soc Paris Bull 1: 296-298, 1898
- Chacko JG, Miller JL, Angtuaco EJ: Spontaneous postpartum resolution of vision loss caused by a progesterone receptorpositive tuberculum sellae meningioma. J Neuroophthalmol 30: 132–134, 2010
- Cohen-Kerem R, Railton C, Oren D, Lishner M, Koren G: Pregnancy outcome following non-obstetric surgical intervention. Am J Surg 90: 467-473, 2005
- 6) Ebner FH, Bornemann A, Wilhelm H, Ernemann U, Honegger J: Tuberculum sellae meningioma symptomatic during pregnancy: pathophysiological considerations. Acta Neurochir (Wien) 150: 189-193, 2008
- Haas JF, Jaenisch W, Staneczek W: Newly diagnosed primary intracranial neoplasms in pregnant women: a populationbased assessment. J Neurol Neurosurg Psychiatry 49: 874– 880, 1986
- Hsu DW, Efird JT, Hedley-White ET: Progesterone and estrogen receptors in meningiomas: prognostic considerations. J Neurosurg 86: 113–120, 1997
- Idowu OE, Shokunbi MT, Amanor-Boadu SD, Roberts OA, Eyo C: Surgical management of tuberculum sellae meningioma in a patient with a twin pregnancy: case report. Surg Neurol 62: 60-63, 2004
- Isla A, Alvarez F, Gonzalez A, Garcia-Grande A, Perez-Alvarez M, Garcia-Blazquiz M: Brain tumor and pregnancy. Obstet Gynecol 89: 19–23, 1997
- Johnson N, Sermer M, Lausman A, Maxwell C: Obstetric outcomes of women with intracranial neoplasms. Int J Gynecol Obstet 105: 56-59, 2009
- 12) Nozaki K, Kikuta K, Takagi Y, Mineharu Y, Takahashi JA, Hashimoto N: Effect of early optic canal unroofing on the

- outcome of visual functions in surgery for meningiomas of the tuberculum sellae and planum sphenoidale. Neurosurgery 62: 839–846, 2008
- 13) Roser F, Nakamura M, Ritz R, Bellinzona M, Dietz K, Samii M: Proliferation and progesterone receptor status in benign meningiomas are not age dependent. Cancer 104: 598-601, 2005
- 14) Saitou Y, Oku Y, Izumoto S, Go J: Rapid growth of a meningioma during pregnancy: relationship with estrogen and progesterone receptors—case report. Neurol Med Chir (Tokyo) 29: 440-443, 1989
- 15) Vougioukas VI, Kyroussis G, Glasker S, Tatagiba M, Scheu-

- fler KM: Neurosurgical interventions during pregnancy and the puerperium: clinical considerations and management. Acta Neurochir (Wien) 146: 1287–1292, 2004
- 16) Wahab M, Al-Azzawi F: Meningioma and hormonal influences. Climacteric 6: 285-292, 2003

Address reprint requests to: Satoshi Shitara, MD, Department of Neurosurgery, Shiga University of Medical Science, Setatsukinowa-cho, Otsu, Shiga 520-2192, Japan. e-mail: s-shitara@umin.ac.jp